

47th ANNUAL DIAGNOSTIC SLIDE SESSION 2006
Case 2006-6

Submitter: Lili-Nazna Hazrati, M.D., William Halliday, M.D.
Department of Paediatric Laboratory Medicine,
Division of Pathology, Room 3205 Black Wing,
University of Toronto,
555 University Avenue,
Toronto, Ontario M5G 1X8,
Canada.

Clinical History:

This 7 ½ month old male infant presented with an enlarging head circumference that was causing concern to his parents and family physician.

Following an U/S (report suggesting a porencephalic cyst), a MRI revealed:



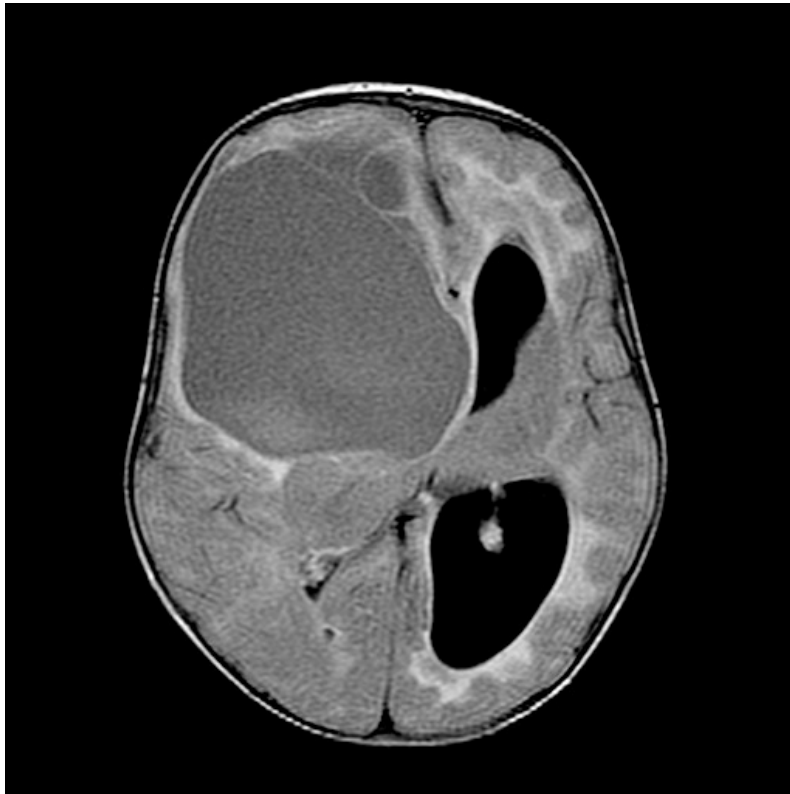

Axial Flair.

Material Submitted: H&E stained slide

Points for Discussion: 1. Diagnosis?
2. Prognosis?