Diagnostic Slide Session Case 2016-9

MacLean P. Nasrallah Mariarita Santi Maria Martinez-Lage

University of Pennsylvania and Children's Hospital of Philadelphia

Disclosures

I have no disclosures.

Clinical history

- 19-year-old male college student with a history of narcolepsy but healthy and active
- Woke up one Saturday morning with:
 - Headache
 - Clumsiness of RUE
 - Forced, dysarthric speech w/ perseverative stereotyped phrases (e.g. "What's going on, I don't know") and limited fluency
 - Lip smacking and chewing automatisms
 - Holding both hands in front of him "as if he'd never seen them before"

Imaging

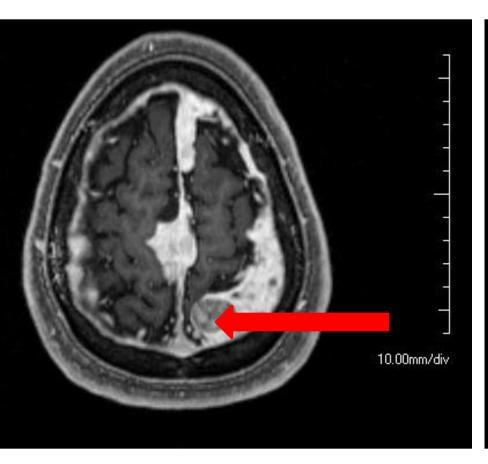

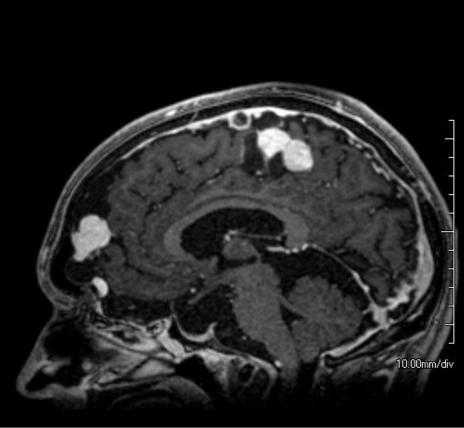

multiple heterogeneously enhancing dural-based masses and dural nodularity

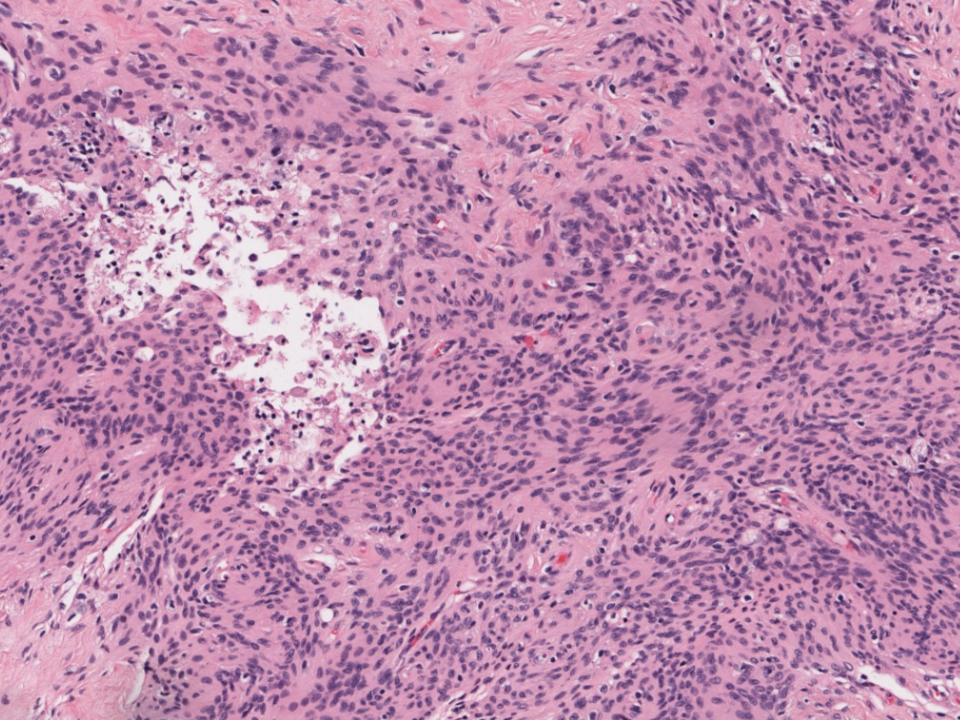

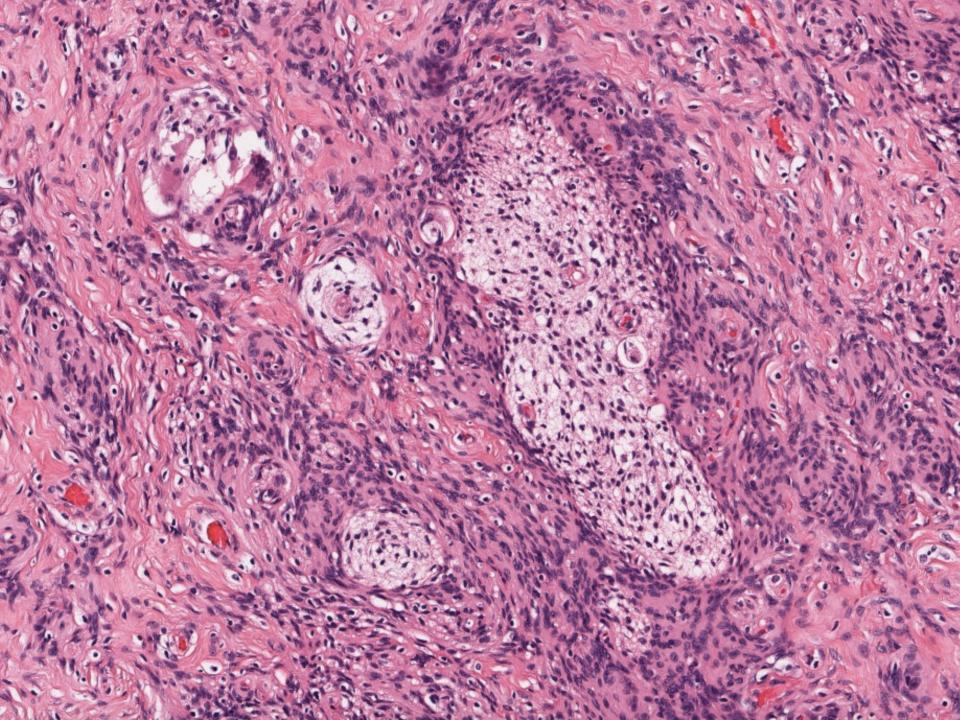

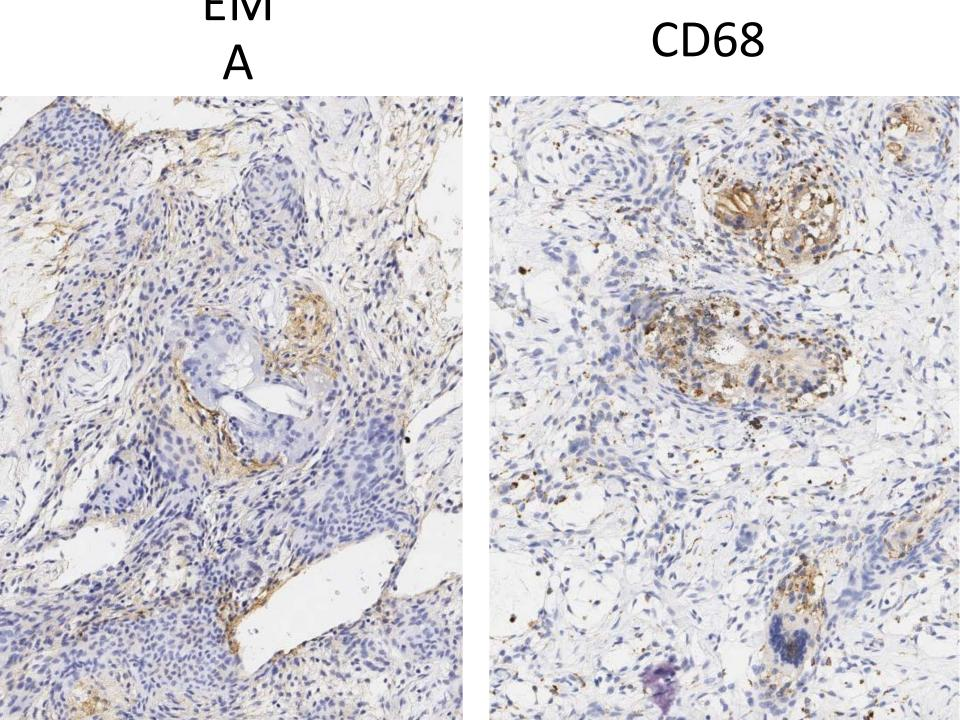

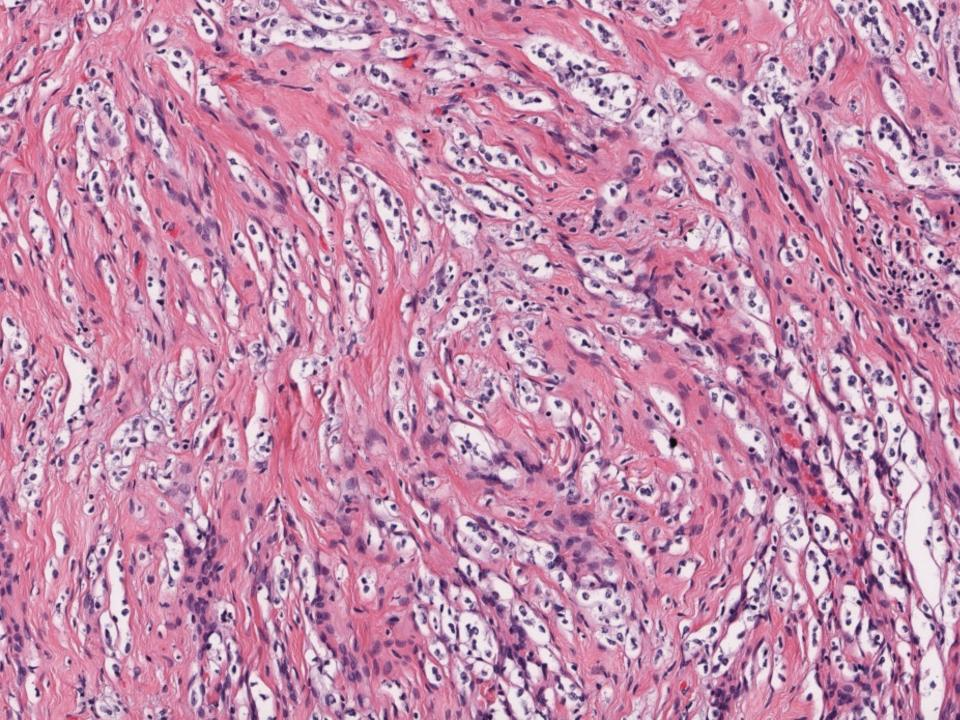

Diagnosis?

Differential Diagnosis

- Neoplasm with reactive meningothelial proliferation and granulomatous changes
 - Germ cell tumor
 - Melanoma
 - Histiocytic
 - Carcinoma
 - Sarcoma
 - Other
- Wegener's granulomatosis-like process
- Fibrotic Rosai-Dorfman disease
- Meningioma (meningiomatosis)
- Infection

synaptophysin

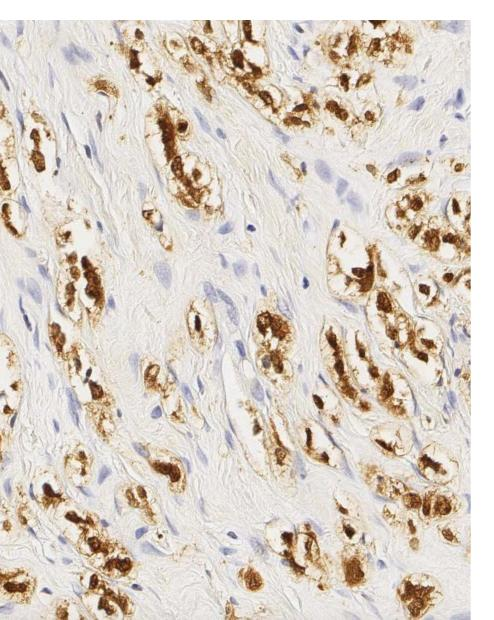

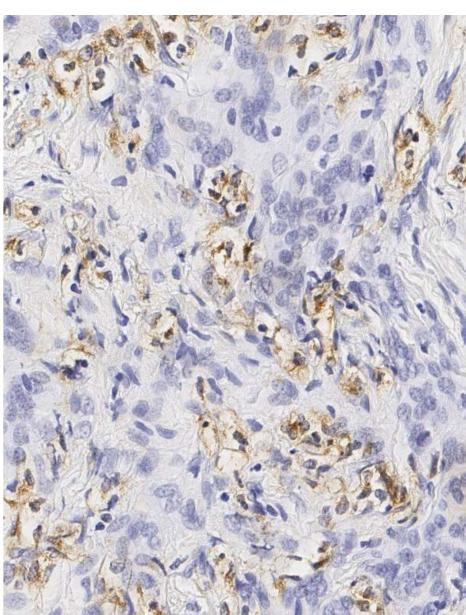

History continued:

- Patient sent home with follow-up
- Case signed out descriptively
- Patient was readmitted for worsening headaches with light sensitivity, nausea, and vomiting.
- He also noted bilateral leg weakness.
- MRI performed and was unchanged.
- A second biopsy was performed.

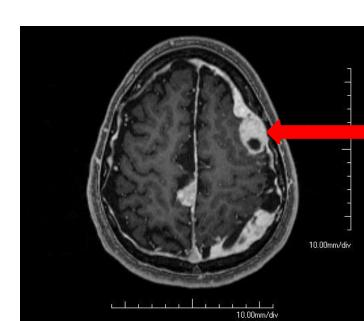

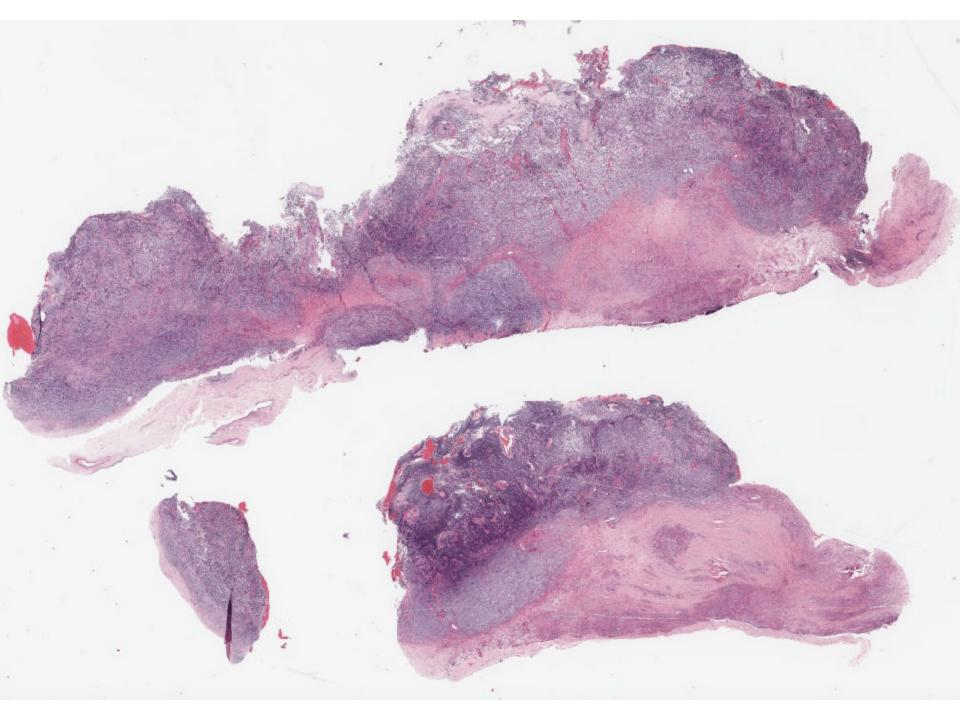

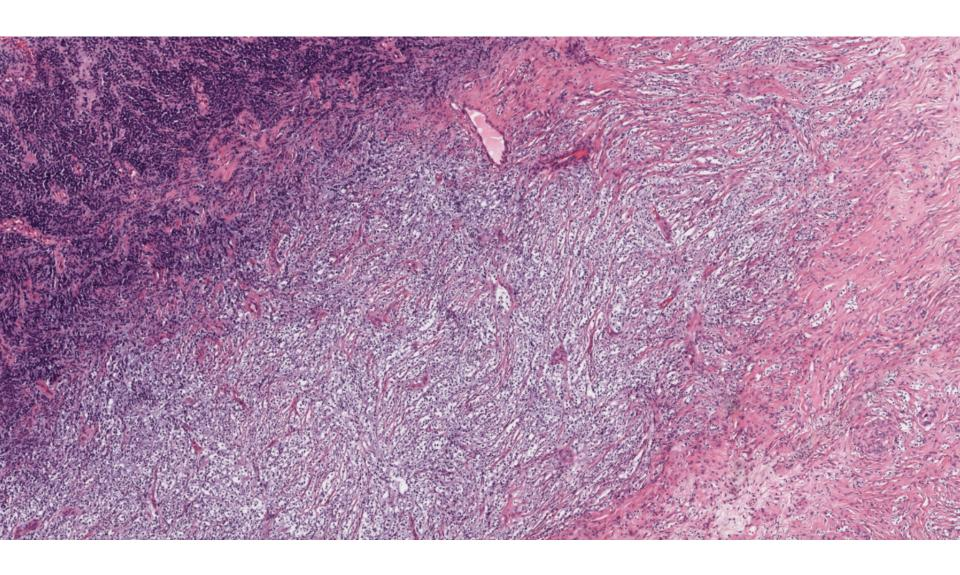

Positive

- \$100
- Chromogranin
- Synaptophysin

Ruled Out:

- Melanoma
- Carcinoma
- Sarcoma
- Meningiomatosis
- Histiocytic neoplasm

IHC

- MelanA, MITF1, tyrosinase, HMB45
- EMA and PR
- GFAP
- Mutant IDH1 (R132H)
- Cam5.2, panCK, AE1/3
- TFE3
- Desmin, myogenin, SMA
- Mic2, ERG
- INI1 retained
- WT1
- Neurofilaments
- PLAP, c-kit, OCT3/4

Negative

Additional results

Co-Deletion of 1p and 19q, with Polysomy Detected in greater than 30 percent of Tumor Cells (ABNORMAL)

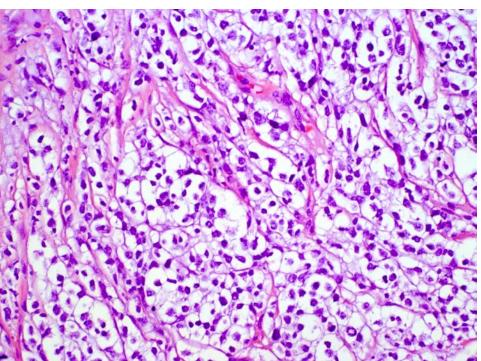

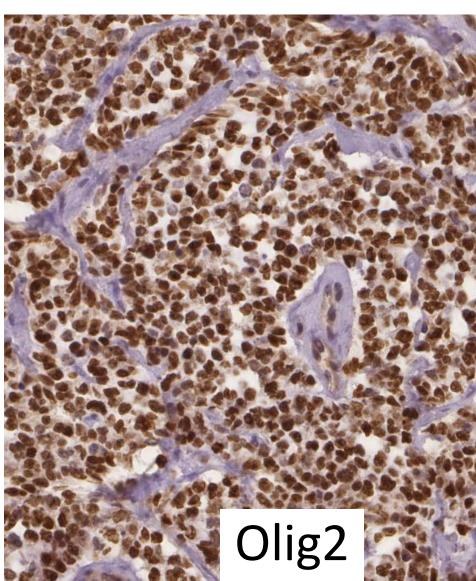

Diagnosis

- Disseminated leptomeningeal glioneuronal tumor
 - With anaplastic transformation

Original Paper

Acta Neuropathologica November 2012, Volume 124, Issue 5, pp 627-641

First online: 01 September 2012

Disseminated oligodendroglial-like leptomeningeal tumor of childhood: a distinctive clinicopathologic entity

Fausto J. Rodriguez M., Arie Perry, Marc K. Rosenblum, Sherry Krawitz, Kenneth J. Cohen, Doris Lin, Stacy Mosier, Ming-Tseh Lin, Charles G. Eberhart, Peter C. Burger Show less

WHO Classification of Tumours of the Central Nervous System

David N. Louis, Hiroko Ohgaki, Otmar D. Wiestler, Webster K. Cavenee, David W. Ellison, Dominique Figarella-Branger, Arie Perry, Guido Reifenberger, Andreas von Deimling

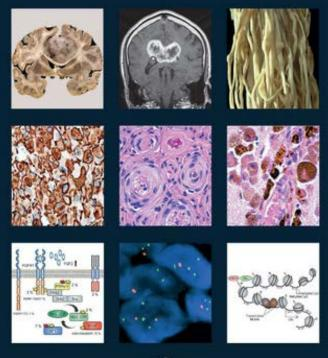



How is our patient?

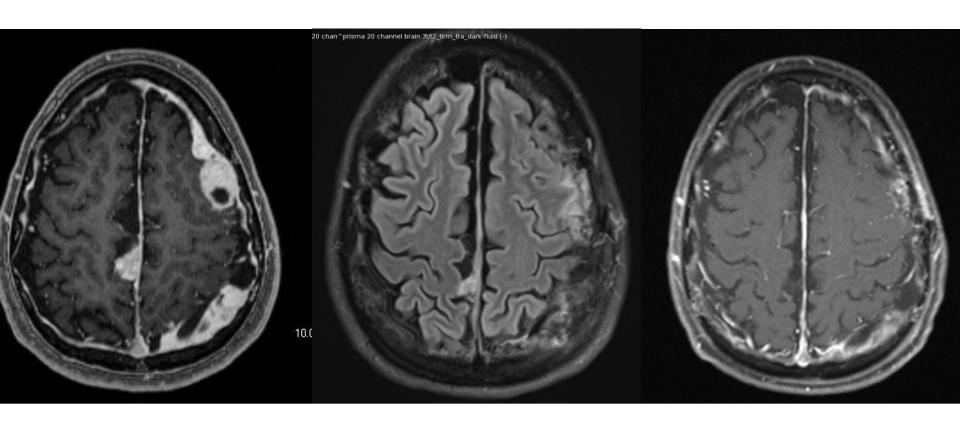

Initial presentation

8/10/2015 (post 7 weeks of temozolamide)

4/17/2016

Thanks

- Maria Martinez-Lage
- Mariarita Santi-Vicini
- Ilya Nasrallah